# **CASE REPORT**

# Two cases of COVID-19 vaccine-related erythema multiforme under the administration of immune checkpoint inhibitors

Ayako Matsuo, Chisa Nakashima\*, Shigeto Yanagihara, Atsushi Otsuka

Department of Dermatology, Faculty of Medicine, Kindai University Hospital, Osaka 589-8511, Japan \* Corresponding author: Chisa Nakashima, chisa313@med.kindai.ac.jp

#### ABSTRACT

The COVID-19 pandemic has increased mRNA vaccine usage and revealed various cutaneous adverse events, such as injection site reactions, urticaria, and morbilliform eruptions. Multiple centers have reported erythema multiforme (EM) as a COVID-19 vaccine-associated adverse event. Our center observed two cases of EM in patients receiving immune checkpoint inhibitors (ICI) after COVID-19 vaccination. Notably, ICI administration is known to cause cutaneous adverse events, including EM. A previous report indicated that administering COVID-19 vaccination to patients receiving ICI treatment could promote severe systemic symptoms. This raise concerns that COVID-19 vaccination might rapidly worsen skin rashes in these patients. Our report demonstrates that skin rash related to COVID-19 vaccine-induced EM in ICI-treated patients does not significantly differ from that of COVID-19 vaccine-related EM. Additionally, in both cases, the skin rash resolved without exacerbation. Further research is necessary to determine optimal management strategies. However, our findings provide reassurance that COVID-19 vaccination is safe in ICI-treated patients and should not be avoided.

Keywords: COVID-19 vaccine; erythema multiforme; immune checkpoint inhibitor

#### **ARTICLE INFO**

Received: 8 August 2023 Accepted: 25 August 2023 Available online: 17 October 2023

#### COPYRIGHT

Copyright © 2023 by author(s). *Trends in Immunotherapy* is published by EnPress Publisher, LLC. This work is licensed under the Creative Commons Attribution-NonCommercial 4.0 International License (CC BY-NC 4.0). https://creativecommons.org/licenses/bync/4.0/

## **1. Introduction**

The global pandemic of COVID-19 has prompted each country to issue an emergency use for COVID-19 vaccines. Recently, several centers have reported multiple COVID-19 vaccine-related cutaneous adverse events<sup>[1–3]</sup>. COVID-19 vaccine-related cutaneous reaction patterns can be divided into type I hypersensitivity reactions, type IV hypersensitivity reactions, autoimmune-related, and functional angiopathies based on pathogenesis<sup>[4]</sup>. Although erythema multiforme (EM) is an inflammatory skin condition classically linked to infections (herpes simplex virus and mycoplasma are the most common causes), several COVID-19 vaccines-related EMs have also been reported.

Immune checkpoint inhibitors (ICIs) are now being increasingly utilized in many more cancer types, and cutaneous immune-related adverse events (cirAEs) are also often observed in these patients. The cirAEs present a variety of clinical manifestations<sup>[5]</sup>. A case of cytokine release syndrome in a colorectal cancer patient recently treated with ICI and triggered by mRNA vaccination was reported<sup>[6]</sup>. The report indicated that administering COVID-19 vaccination to patients receiving ICI treatment could promote severe systemic symptoms. This raise concerns that COVID-19 vaccination might rapidly worsen skin rashes in these patients. Here, we reported two cases of COVID-19 vaccine-associated EM under ICI administration.

## 2. Case synopsis

#### 2.1. Case 1

A 68-year-old male came to our department because of his erythema and blisters. He had a history of recurrent gastric cancer and had been submitted to the fifth dose of nivolumab treatment. He also received the first dose of the COVID-19 vaccine six days later after nivolumab treatment. Ten days after nivolumab administration, erythema and blisters appeared. Clinical findings revealed scattered purple-red erythema on the extremities and trunk and edematous erythema and some tense vesicles on his hands (**Figure 1A**). Laboratory investigation revealed no abnormalities except for a mild deviation of liver enzymes. A skin biopsy of the hand erythema revealed hyperkeratosis, individual cell necrosis of keratinocytes in the epidermis, and vacuolar change at the epidermal-dermal interface were revealed (**Figure 1B**). Since there was no relapse of symptoms after re-administration of nivolumab and there were no episodes of viral infection or drug eruptions we diagnosed EM after COVID-19 vaccination. He was treated with topical steroid ointment of a very strong class, and the erythema quickly faded.

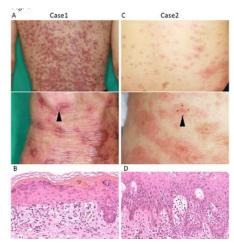

**Figure 1.** Clinical appearance and histology of two cases at initial examination. (**A**) clinical pictures of case 1 (the back and dorsal hand); the skin biopsy site is indicated by an arrow-head; (**B**) histology of H & E staining of case 1; (**C**) clinical pictures of case 2 (the back and abdomen); (**D**) histology of H & E staining of case 2. (**B**)(**D**) scale bar is 100 mm.

#### 2.2. Case 2

A 46-year-old female came to our department because of her erythema. She was receiving pembrolizumab (anti-PD-1 antibody) for primary lung cancer. She received a second dose of the COVID-19 vaccine (Moderna), and approximately 20 days later, she presented to our department with edematous erythema over most of her body (**Figure 1C**). A skin biopsy of the abdominal erythema revealed vacuolar lesions and interface dermatitis (**Figure 1D**). Based on the above, a case of EM was diagnosed. Erythema was mild, but there was concern about exacerbation due to previous cases<sup>[6]</sup>. Therefore, she started on prednisolone (PSL) 60 mg/day. PSL was then tapered off, but there was no flare-up of the skin rash.

In addition, immunohistochemical analysis was performed to examine the subset of T cells infiltrating into the skin in 5 cases of EM after COVID-19 vaccination (3 without ICI administration and 2 with ICI administration). In these cases, both CD4+ and CD8+ T cells infiltrated the epidermis and dermis and were also present around blood vessels in the dermis in two cases (**Figure 2A**). The number of CD4+ and CD8+ T cells infiltrating the skin at an average of 5 high-magnification views was similar regardless of ICI administration (**Figure 2B**).

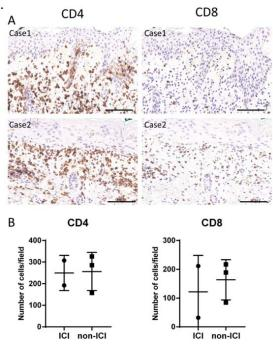

**Figure 2.** Immunohistochemistry of CD4 and CD8. (**A**) immunohistochemical analysis of CD4 and CD8 was performed in 5 cases of EM after COVID-19 vaccination (3 without ICI administration and 2 with ICI administration). The upper panel presents the immunohistochemistry of CD4 and CD8 in the two cases. The scale bar is 100 mm; (**B**) the lower graph shows the number of CD4+ and CD8+ cells infiltrating into the skin in the average of 5 high magnification fields among 5 cases of EM associated with the COVID-19 vaccine.

## 3. Case discussion

In the present study, we experienced two cases of EM that developed after COVID-19 vaccination under ICI administration. Although several case reports of EM associated with the COVID-19 vaccine have been published, the mechanism of erythema in COVID-19 vaccinees remains unclear. The infiltrating T cells in EM vary based on the underlying cause. HSV-specific CD4+ Th1 cells are recruited to the skin by viral antigens and trigger an inflammatory cascade, potentially leading to herpes virus-associated-EM<sup>[7]</sup>. In cases of ICI-induced cirAE leading to SJS/TEN, epidermal infiltration of CD8+ T lymphocytes and increased expression of PD-L1 in keratinocytes have been reported in skin tissues<sup>[8]</sup>. In our cases, there was no significant variation in the amount of CD4+ and CD8+ T cells on the skin between COVID-19 vaccine-induced EMs in the presence of ICI therapy and those caused by COVID-19. In case 2, where the rash was more severe, topical steroids were the only necessary treatment. Therefore, COVID-19 vaccine-related EMs under ICI treatment do not necessarily exacerbate skin rash symptoms in all cases, in contrast to COVID-19 vaccine-associated EMs. Further research is necessary to determine optimal management strategies. However, our findings provide reassurance that COVID-19 vaccination is safe in ICI-treated patients and should not be avoided.

# **Conflict of interest**

The authors declare no conflict of interest.

# References

- McMahon DE, Amerson E, Rosenbach M, et al. Cutaneous reactions reported after Moderna and Pfizer COVID-19 vaccination: A registry-based study of 414 cases. *Journal of the American Academy of Dermatology* 2021; 85(1): 46–55. doi: 10.1016/j.jaad.2021.03.092
- 2. Nakashima C, Kato M, Otsuka A. Cutaneous manifestations of COVID-19 and COVID-19 vaccination. *The Journal of Dermatology* 2023; 50(3): 280–289. doi: 10.1111/1346-8138.16651
- 3. Ishikawa O, Nishio M, Ishibuchi T. Clinical analysis of 22 cases with cutaneous reactions after COVID-19 vaccination. *Japanese Journal of Dermatology* 2021; 131: 2595–2604.
- 4. Gambichler T, Boms S, Susok L, et al. Cutaneous findings following COVID-19 vaccination: Review of world

literature and own experience. *Journal of the European Academy of Dermatology and Venerelogy* 2022; 36(2): 172–180. doi: 10.1111/jdv.17744

- 5. Nadelmann ER, Yeh JE, Chen ST. Management of cutaneous immune-related adverse events in patients with cancer treated with immune checkpoint inhibitors: A systematic review. *JAMA Oncology* 2022; 8(1): 130–138. doi: 10.1001/jamaoncol.2021.4318
- 6. Au L, Fendler A, Shepherd STC, et al. Cytokine release syndrome in a patient with colorectal cancer after vaccination with BNT162b2. *Nature Medicine* 2021; 27(8): 1362–1366. doi: 10.1038/s41591-021-01387-6
- 7. Zhao Q, Fang X, Pang Z, et al. COVID-19 and cutaneous manifestations: A systematic review. *Journal of the European Academy of Dermatology and Venerelogy* 2020; 34(11): 2505–2510. doi: 10.1111/jdv.16778
- 8. Shirouchi K, Koshikawa S, Shinya K, et al. Reduced expression of programmed cell death 1 and programmed cell death ligand 1 in infiltrating inflammatory cells of lichen planus without administration of immune checkpoint inhibitors. *The Journal of Dermatology* 2021; 48(9): 1428–1432. doi: 10.1111/1346-8138.15977